

Hunter S, Minett T, Polvikoski T, Mukaetova-Ladinska E, Brayne C. [Re-examining tau-immunoreactive pathology in the population: granulovacuolar degeneration and neurofibrillary tangles](#). *Alzheimer's Research & Therapy* 2015,7(1), 57.

Copyright:

© 2015 Hunter et al. Open Access. This article is distributed under the terms of the Creative Commons Attribution 4.0 International License (<http://creativecommons.org/licenses/by/4.0/>)

DOI link to article:

<http://dx.doi.org/10.1186/s13195-015-0141-2>

Date deposited:

11/01/2016



This work is licensed under a [Creative Commons Attribution 4.0 International License](http://creativecommons.org/licenses/by/4.0/)

RESEARCH

Open Access



Re-examining tau-immunoreactive pathology in the population: granulovacuolar degeneration and neurofibrillary tangles

Sally Hunter^{1*}, Thais Minett^{1,2}, Tuomo Polvikoski³, Elizabeta Mukaetova-Ladinska³, Carol Brayne¹ and the Cambridge City over-75s Cohort Collaboration

Abstract

Introduction: Alzheimer's disease (AD) is associated with neurofibrillary pathology, including neurofibrillary tangles (NFT), neuritic plaques (NP) and neuropil threads containing aggregated microtubule associated protein tau. Aggregated tau is also associated with granulovacuolar degeneration (GVD). The relationships between tau, GVD, NFT and dementia are unclear.

Methods: We assessed hippocampal (CA1) tau-immunoreactive GVD and NFT pathology in brain donations from the population-representative Cambridge City over 75s Cohort (CC75C) using the CERAD protocol and a modified protocol that included a morphological characterisation of tau-immunoreactive deposits within neurons as NFTs or as GVD. Associations between GVD, NFT and dementia were investigated.

Results: Hippocampal pyramidal neurons affected with either NFT or GVD are common in the older population. Some tau-immunoreactive deposits resemble ghost GVD neurons. Tau immunoreactivity identified GVD in 95 % cases rated as none with haematoxylin and eosin staining. Both severe NFT (odds ratio (OR) 7.33, 95 % confidence interval (CI) 2.01; 26.80, $p = 0.003$) and severe GVD (OR 7.48, 95 % (CI) 1.54; 36.24, $p = 0.012$) were associated with dementia status. Increasing NFT (OR 2.47 95 % (CI) 1.45; 4.22, $p = 0.001$) and GVD (OR 2.12 95 % (CI) 1.23; 3.64, $p = 0.007$) severities are associated with increasing dementia severity. However, when the analyses were controlled for other neuropathologies (NFT, NP, Tau-DNA binding Protein-43 and amyloid deposits), the associations between GVD and dementia lost significance.

Conclusions: Current neuropathological assessments do not adequately evaluate the presence and severity of the GVD pathology and its contribution to dementia remains unclear. We recommend that protocols to assess GVD should be developed for routine use and that tau, in a non-PHF associated conformation, is reliably associated with GVD.

Introduction

Alzheimer's disease (AD) is characterised clinically by memory loss, cognitive impairment and behavioural problems [1], and neuropathologically by neuronal and synaptic loss and by various deposits containing the amyloid-beta protein (A β) and aggregated microtubule-associated protein tau in the form of neurofibrillary pathologies including neurofibrillary tangles (NFT),

dystrophic neurites in neuritic plaques (NP) and neuropil threads (NT) [2]. Assessments of these lesions form the basis for the neuropathological confirmation of a clinical diagnosis of probable AD according to the Consortium to Establish a Registry for Alzheimer's Disease (CERAD) protocol [2, 3] and the assessment of tau-immunoreactive (IR) changes according to Braak stage [4, 5]. The assessments for neuropathologically diagnosing AD have been updated recently to include assessments of A β deposits [6, 7].

The tau-associated pathologies, visualised by various methods and assessed using both the CERAD protocol [2, 3] and Braak staging [5, 8], include NFT, NP and NT. NFT are intracellular fibrous inclusions composed of

* Correspondence: seh66@medschl.cam.ac.uk

¹Department of Public Health and Primary Care, Institute of Public Health, Forvie Site, University of Cambridge School of Clinical Medicine, Box 113 Cambridge Biomedical Campus, Cambridge CB2 0SP, UK
Full list of author information is available at the end of the article

paired helical filaments (PHFs) of aggregated and often hyperphosphorylated tau [9]. The CERAD protocol [2, 3] counts only those neurons with mature, robustly staining NFT; those neurons with diffuse or granular staining are classified as pre-tangles and are not counted. The morphology of tau-IR cytoplasmic inclusions is not considered. The presence of extracellular ghost NFT, the remains of NFT after the neuron has died, are noted in both CERAD and Braak staging. These are assessed on haematoxylin and eosin (H & E) or silver stained slides because many tau-IR epitopes associated with NFT are lost [10].

In addition to the well-recognised AD-associated pathologies and argyrophilic grains in argyrophilic grain disease (AGD) [11], various studies have demonstrated that the dense granules of granulovacuolar degeneration (GVD) also react with tau antibodies directed against various epitopes [10, 12–15] but not those directed against some conformational epitopes specific for PHFs [16, 17]. The possibility of potential confusion relating to the interpretation of tau-IR pathology has been noted previously [15]. GVD, first described by Teofil Simchowicz [18], is characterised by neurons with two or more double membrane-bound cytoplasmic vacuoles containing an electron-dense granule [19] and are usually assessed on H & E slides. GVD is noted in the CERAD protocol as present or absent in the hippocampus [2, 3]. GVD is distinct from other tau-IR granules described previously that lack membrane enclosed vacuoles and have been interpreted as PHF core bodies [20].

GVD within hippocampal pyramidal cells has previously been associated with increasing age and AD [21–23] and is associated with intraneuronal accumulation of tau protein [21]. GVD is also found in other neurodegenerative disorders, including Pick's disease, multiple system atrophy with Parkinsonism, amyotrophic lateral sclerosis with dementia, Down syndrome and progressive supranuclear palsy [15, 24, 25]. Previous work has suggested a possible progression of development for GVD [23, 26], ranging from a few cytoplasmic granulovacuolar inclusions to neurons completely filled with granulovacuolar inclusions, which may follow topographical stages [15, 27]. While the association of GVD with AD has long been noted [12, 21], a recent study estimating the contributions of rare or disregarded pathologies [28] found no significant association between GVD and dementia when plaques and tangles were controlled for—raising questions relating to the significance of GVD to dementia.

The literature reviewed suggests that the relationship between GVD and dementia is unclear and that there is potential for confusion in interpretations of tau-IR pathologies. We examined the pathology of tau-IR GVD and NFT in detail in the cornu ammonis (CA) fields of the

hippocampus in the population-based Cambridge City over-75s Cohort (CC75C) with an antibody against the C-terminal portion of tau that is not dependent on phosphorylation or PHF-specific epitopes. We categorised neuronal tau pathology as NFT, GVD or mixed (NFT +GVD), and investigated how this detailed morphology relates to current assessments of GVD and tau pathology according to well-accepted protocols and relates to the associations between NFT, GVD and dementia.

Materials and methods

The study sample

CC75C is a population-based, longitudinal study of aging and dementia with a brain donation programme [29]. Each study participant gave consent to participate and for brain donation. Consent for brain donation was also given by next of kin. Each phase of the CC75C study has been approved by the Cambridge Research Ethics Committee.

At the time of this study a total of 237 brain donations had CERAD measures, of which 211 cases were included for all analyses. Twenty five slides were not available or the area of interest was not present on the slide to score tau-IR GVD, NFT and GVD+NFT. For one slide, CA1 was not evaluable owing to complete neuronal loss.

A consensus diagnosis for dementia status at death consistent with *Diagnostic and Statistical Manual of Mental Disorders* 4th edition (DSM-IV) criteria [30] was agreed by clinicians, blinded to neuropathology reports, using post-mortem review of all clinical information including proxy informant data, death certificates and retrospective informant data after death. Dementia severity was rated as none, minimal, mild, moderate and severe [31]. Where dementia severity could not be rated it was scored as unknown.

Neuropathological protocols

Brain collection for this study occurred between 1989 and 2009. After death, the brains were removed as soon as possible in the local mortuary. The brains were bisected in the sagittal plane. One cerebral hemisphere was dissected coronally into approximately 1 cm slices, macroscopically examined and then snap-frozen to -80°C . The other half of the brain was fixed in formalin for at least 6 weeks and dissected coronally into approximately 1 cm slices. For diagnostic purposes, tissue blocks for paraffin embedding were taken from the hippocampus (at the level of the lateral geniculate body), entorhinal cortex (at the level of the mammillary body), frontal, temporal, parietal and occipital lobes, basal ganglia, thalamus, pons, medulla, cerebellum and two levels of the midbrain. Serial sections from the paraffin-embedded brain tissue samples were assessed for neuropathology blind to clinical status according to the CERAD protocol [2, 3] and Braak stage [4, 5]. All slides were produced by the Cambridge Brain

Bank, Cambridge, UK and assessments were performed blind to clinical status by neuropathologists at Addenbrooke's Hospital, Cambridge, UK. All immunostained sections for diagnosis were counterstained with Ehrlich's haematoxylin with diaminobenzidine as the chromagen.

Lewy bodies were assessed as present or absent using 10 µm sections stained with H & E in combination with slides stained with anti-ubiquitin antibody (pAb BR 251, Z0458; DAKO, Glostrup, Denmark) (first 174 donations) or with anti-α-synuclein (SA3400; Biomol International, Enzo Life Sciences, Farmingdale, New York, USA) (last 63 cases). Aβ deposits as senile plaques and cerebral amyloid angiopathy (CAA) were visualised with Congo red and/or anti-Aβ antibody (M872, Clone 6 F/3D; DAKO) on 10 µm sections and assessed as none, mild, moderate or severe according to the CERAD protocol [2].

Inclusions reactive with tar-DNA binding protein 43 (TDP-43) were assessed using 9 µm sections from the hippocampus and entorhinal cortex stained with anti-TDP-43 antibody (pS409/410-2; Cosmo Bio Co. Ltd, Tokyo, Japan). Slides were counterstained with Harris' haematoxylin with diaminobenzidine as the chromagen. Solid neuronal inclusions were assessed, based on the protocol in Neumann et al. [32], as none (no inclusions), minimal (one inclusion per slide), mild (one or more inclusions in up to half the fields of view per slide), moderate (a few inclusions in over half the fields of view per slide) or severe (a few inclusions in most fields of view per slide).

Sections 10 µm thick from the hippocampus and entorhinal cortex were immunostained with anti-tau monoclonal antibody (mAb) 11.57 (supplied by The Cambridge Brain Bank, dilution 1:5; gift donated by Professor Claude Wischik, University of Aberdeen, UK) to visualise NFT, NP and dystrophic neurites. mAb 11.57 was raised against a pronase-treated PHF core sub-fraction and recognises a phosphorylation and conformation-independent epitope in the C-terminal region of tau [12]. mAb 11.57 recognises NFT, NP, NT and GVD bodies and the grains of AGD but not ghost NFT [12, 33]. During the diagnostic process, an experienced neuropathologist scored the severity of NFT according to the CERAD protocol [2, 3] as either none, mild, moderate or severe. GVD, defined as neurons with two or more membrane-bound cytoplasmic vacuoles containing a basophilic granule, was rated according to the CERAD protocol [2, 3] as present or absent on hippocampal sections 10 µm thick stained with H & E.

A second protocol was designed to assess the separate tau-IR pathologies based on morphology. Tau-IR NFT (defined as neurons with fibrous deposits of tau and no vacuoles containing an electron dense granule), tau-IR GVD (defined as neurons with two or more membrane-bound cytoplasmic vacuoles containing a tau-IR dense granule and no fibres) and neurons containing mixed pathology with both fibrous and granulovacuolar pathology

(NFT+GVD) were scored at 100× magnification as none, an isolated example per area, and as mild, moderate or severe by comparison with the reference images for NFT from the CERAD protocol [3]. The same slides were assessed with both protocols. Higher magnifications (200× and 400×) were used to assess the detailed morphology of any tau-IR structures that could not be classified at lower magnification (100×). Separate scores for the hippocampal regions CA1 and CA2–3, the regions most associated with tau immunoreactivity, were generated by SH and inter-rated by TP. Regions CA2 and CA3 were combined for scoring owing to difficulties in reliably defining the CA2–CA3 boundary. Photomicrographs were taken with a Leica DM LB microscope with a DC500 digital camera Wetzlar, Germany.

Inter-rater analysis

The extent of agreement between two raters (SH and TP) in relation to severity of NFT, GVD and NFT+GVD in CA1 and CA2–3 was assessed by calculating Gwet's AC2 coefficients (Table 1). This is a paradox-resistant alternative to Kappa's coefficient when the overall percentage agreement is high [34]. The coefficient calculations were performed using Agreestat 2011.2 (Advanced Analytics, Gaithersburg, MD, USA). The extent of agreement was assessed using the benchmark proposed by Landis and Koch [35]; a coefficient >0.6 indicates substantial agreement and a value >0.8 near-perfect agreement. In general, NFT and GVD were seen to have AC2 coefficients >0.6, implying substantial agreement, which was more marked in CA1 (Table 1). The only exception was for NFT+GVD in CA2–3 (AC2 = 0.13), where agreement was poor. This was most probably due to a combination of differences in assigning the CA1/CA2 boundary and the rarity of neurons with both tau-IR NFT and GVD pathologies. Data for NFT+GVD were not included in further analyses.

Table 1 Inter-rater reliability on tau-IR GVD, NFT and GVD+NFT by hippocampal area

	AC2	SE	95 % CI (AC2)	p value
CA2–3				
NFT	0.73	0.11	0.51–0.95	<0.001
NFT+GVD	0.13	0.22	–0.33 to 0.58	0.568
GVD	0.67	0.09	0.49–0.85	<0.001
CA1				
NFT	0.89	0.06	0.77–1.00	<0.001
NFT+GVD	0.76	0.09	0.57–0.96	<0.001
GVD	0.76	0.08	0.60–0.92	<0.001

AC2 Gwet's coefficient, CA cornus ammonis, CI confidence interval, GVD granulovacuolar degeneration, NFT neurofibrillary tangles, SE standard error

Statistical analysis

Inter-rater reliability was not substantial for NFT+GVD in CA2–3, so further analyses were restricted to NFT and GVD in the CA1 area only. The mean (standard deviation) is presented when applicable.

The relationships between tau-IR GVD and NFT with dementia status were verified using logistic regression. Dementia status was defined as the dependent variable and tau-IR scores in CA1 as independent variables. Three hierarchical models were created: model 1 controlled for sex and age at death; model 2 was additionally controlled for NFT and NP; and model 3 additionally controlled for TDP-43 and amyloid deposits. The same approach was used to verify the relationships between tau-IR GVD and NFT with dementia severity, using ordinal logistic regression.

The Spearman coefficient (*r*) was calculated to verify the relationships between different pathologies and different protocols. All tests were two-tailed. Statistical analyses were performed using statistical package STATA, version 12 College Station, Texas, USA.

Results

In total, 211 brains were included in the sample. Among them, 147 (70 %) were women. Mean age of death was 90.97 (4.51) years. Dementia status at death could not be determined in eight (4 %) participants, 71 (34 %) did not have dementia and 132 (63 %) had dementia at death.

Both NFT and GVD were common; using the new protocol, 91 % of the cases surveyed showed both GVD and NFT in the hippocampal CA1 fields, 1 % had NFT with no GVD, 4 % had GVD with no NFT and 4 % had neither NFT nor GVD pathology.

Relationship between CERAD assessments and the new protocol

Table 2 presents a comparison between CERAD protocol GVD scores (columns) and the morphologically separated tau-IR GVD scores from the modified protocol (rows). Assessments using H & E slides underestimated GVD pathology: 95 % (54/57) of cases scored as having

no GVD according to the CERAD protocol were scored as having at least mild GVD in CA1 according to the tau-IR stain.

Table 3 compares CERAD scores for NFT with those from the new protocol. Even though both the CERAD protocol and our modified tau-IR protocol scores represent the CA1 area, the correlation between those NFT scores was moderate (*n* = 126, *r* = 0.67, *p* < 0.001).

Relationship between NFT and GVD

Table 4 compares the scores for NFT and GVD according to the CERAD protocol assessments.

There was no significant correlation between NFT and GVD assessed with the CERAD protocol (*n* = 126, *r* = −0.03, *p* = 0.760).

Table 5 compares the scores for NFT and GVD according to the new tau-IR protocol.

There was moderate correlation between NFT and GVD using the new tau-IR protocol (*n* = 211, *r* = 0.65, *p* < 0.001).

Relationships between dementia and tau-IR pathologies

Analyses for tau-IR were conducted on 211 brain donations. Only two cases with hippocampal Lewy body pathology and only a few cases with moderate/severe CAA were identified; these neuropathologies were therefore not included in further analyses. The distributions between dementia severity and various hippocampal neuropathologies are shown in Additional file 1.

The relationship between dementia and tau-IR GVD was verified by logistic regression with dementia status as the dependent variable and tau-IR GVD in CA1 status as the independent variable. The analysis was controlled by sex and age at death in model 1 (Table 6). Severe tau-IR GVD was significantly related to dementia regardless of sex and age of death; however, when the analyses were also controlled by NFT and NP (Table 6, model 2), the relationship between dementia and severe tau-IR GVD lost significance. The loss of significance remained when hippocampal TDP-43 and amyloid deposits (see Additional file 1) were controlled for (Table 6, model 3).

Table 2 Comparison of GVD scores from the two protocols

Tau-IR GVD score ^a	CERAD protocol GVD score	
	No	Yes
No	3 (5)	1 (1)
Mild	21 (37)	18 (26)
Moderate	21 (37)	31 (45)
Severe	12 (21)	19 (28)

Data presented as *n* (%). Some GVD scores were marked as missing from the CERAD assessment, and therefore data are for cases which did have CERAD GVD scores (*n* = 126)

^aFrom the modified protocol

CERAD Consortium to Establish a Registry for Alzheimer disease, GVD granulovacuolar degeneration, IR immunoreactive

Table 3 Comparison of NFT scores from the two protocols

Tau-IR NFT score ^a	CERAD protocol NFT score			
	No	Mild	Moderate	Severe
No	2 (67)	8 (17)	4 (5)	2 (3)
Mild	1 (33)	31 (67)	26 (32)	3 (4)
Moderate	0 (0)	7 (15)	40 (49)	27 (34)
Severe	0 (0)	0 (0)	11 (14)	48 (60)

Data presented as *n* (%). One score for NFT was marked as missing, and therefore data are for cases which did have CERAD NFT scores (*n* = 210)

^aFrom the modified protocol

CERAD Consortium to Establish a Registry for Alzheimer disease, IR immunoreactive, NFT neurofibrillary tangles

Table 4 Relationship between CERAD scores for NFT and GVD

CERAD protocol GVD score	CERAD protocol NFT score			
	No	Mild	Moderate	Severe
No	1 (100)	15 (43)	18 (43)	23 (48)
Yes	0 (0)	20 (57)	24 (57)	25 (52)

Data presented as *n* (%)
CERAD Consortium to Establish a Registry for Alzheimer disease, GVD granulovacuolar degeneration, NFT neurofibrillary tangles

The relationships between dementia severity and severity of tau-IR GVD and NFT were tested using ordinal logistic regressions controlling for sex and age at death in model 1 (Table 7). For these analyses, tau-IR scores were dichotomised into none/isolated/mild vs. moderate/severe. Increasing tau-IR GVD and tau-IR NFT severities were significantly associated with increasing dementia severity (Table 7, model 1). However, when the analysis was also controlled by NFT and NP (see Additional file 1), the relationship between dementia severity and tau-IR GVD was weaker and lost significance (Table 6, model 2). The loss of significance remained when hippocampal TDP-43 and amyloid deposits (see Additional file 1) were controlled for (Table 6, model 3).

Descriptions of tau-IR pathology

Hippocampal pyramidal neurons can develop NFT, GVD or, less commonly, co-existing GVD and NFT as illustrated in Fig. 1.

In Fig. 2a, GVD granules in neurons can be seen to range from a few weakly staining, and very rarely, non-staining granules within a neuron to an increasing number of membrane-enclosed granules until the whole cell body is filled with intensely staining GVD. Distended neuronal bodies with large swollen GVD bodies can also be seen (Fig. 2a, neuron 5). This can be compared with the well-accepted progression in NFT ranging from a few lightly stained cytoplasmic filaments (Fig. 2b, c, neurons i) to robustly staining mature fibrous NFT (Fig. 2b, c, neurons ii), with ghost NFT as an end stage (Fig. 2d, area iii). There is a possibility that advanced stages of GVD could be mistaken for NFT, as seen in Figs. 1 and 2. The CA2 area at low power in Fig. 1 appears to

Table 5 Relationship between new protocol scores for NFT and GVD

GVD score from tau-IR protocol	NFT score from tau-IR protocol			
	No	Mild	Moderate	Severe
No	8 (50)	1 (2)	0 (0)	2 (3)
Mild	7 (44)	38 (62)	9 (12)	3 (5)
Moderate	1 (6)	22 (36)	45 (60)	21 (36)
Severe	0 (0)	0 (0)	21 (28)	33 (56)

Data presented as *n* (%)
GVD granulovacuolar degeneration, IR immunoreactive, NFT neurofibrillary tangles

contain at least three neurons with robustly staining cytoplasmic inclusions, but at higher magnifications only one neuron from the marked area contains NFT, with others showing advanced GVD or a combination of GVD-like and fibrous inclusions.

Very rarely, neurons with GVD also contained one or more discrete fibrous bundles (Fig. 1b, neuron 5) that could not be classified as NFT or GVD/NFT mixed and so were not included in the assessments. Pyramidal neurons with diffuse cytoplasmic tau reactivity, often with a defined line around the nucleus (Fig. 1b, neurons 4) and previously described in association with AGD [36], seen in the hippocampal areas CA1, CA2 and CA3 were also not included in assessments for this study.

In addition to the well-recognised ghost tangles associated with NFT, we also found what appeared to be extracellular ghost GVD, showing clear granulovacuolar inclusions but no evidence of a living neuron, examples of which are shown in Fig. 3. Unlike ghost NFT, these retained reactivity with mAb 11.57.

Discussion

We found more GVD pathology using tau-IR than was detected by H & E, suggesting that GVD is missed with current protocols. The associations between dementia and both hippocampal (CA1) NFT and GVD are significant. Additionally, the severity of both NFT and GVD were significantly associated with dementia severity. However, the association between GVD and dementia lost significance when NFT, NP and other pathologies were controlled for.

We find that there is a potential for misinterpretation of tau pathology. Since many anti-tau antibodies react with both NFT and GVD, there is potential for neurons with GVD to be mistaken for pre-tangles and neurons with severe GVD to be mistaken for NFT at low magnifications. We also found tau-IR deposits resembling ghost GVD neurons that appeared morphologically different from ghost NFT.

This study has limitations. The selection of anti-tau immunostained slides used in this study was from the historical diagnostic collection and assessments were semi-quantitative and not stereological [37]; this may introduce bias because we assume a single slide will represent a specific case adequately. Since comparison of the scoring protocols required that we use the same diagnostic slides, missing slides—perhaps due to breakage over the ~25 years of the study to date—may introduce bias.

Our assessments of Lewy bodies are based on older protocols for 174/241 cases and therefore scores for Lewy bodies might be underestimates. Both hippocampal Lewy bodies and CAA were rare and not included in analyses.

Table 6 Logistic regression models showing the relationships between hippocampal pathologies and presence of clinical dementia

	Model 1			Model 2			Model 3		
	OR	CI	p value	OR	CI	p value	OR	CI	p value
GVD-IR									
Mild	1.04	(0.25–4.38)	0.956	1.00	(0.23–4.35)	1.000	1.00	(0.22–4.52)	0.998
Moderate	1.55	(0.38–6.31)	0.542	1.07	(0.24–4.76)	0.931	1.03	(0.22–4.80)	0.972
Severe	7.48	(1.54–36.24)	0.012	3.90	(0.71–21.45)	0.118	3.81	(0.65–22.41)	0.139
NFT-IR									
Mild	1.21	(0.37–3.93)	0.753	1.26	(0.38–4.25)	0.705	1.39	(0.36–5.45)	0.635
Moderate	2.27	(0.70–7.31)	0.170	1.66	(0.46–5.98)	0.435	2.61	(0.61–11.19)	0.198
Severe	7.33	(2.01–26.80)	0.003	4.86	(1.17–20.28)	0.030	9.99	(1.97–50.54)	0.005

Model 1 controlling for age and sex; model 2 additionally controlling for NFT and NP; model 3 additionally controlling for TDP-43 and amyloid deposits

CI confidence interval, GVD granulovacuolar degeneration, IR immunoreactive, NFT neurofibrillary tangles, NP neuritic plaques, OR odds ratio, TDP-43 Tar-DNA binding protein 43

In any study of this type, brains donated at death represent a cross-section of the cohort at a specific terminal point. While the presentation of GVD morphology in Fig. 2 appears to represent a progression of increasing severity, this is not certain. Additionally, the morphological similarity of structures in Fig. 3 to ghost GVD neurons is circumstantial. These interpretations would need to be confirmed by longitudinal studies.

Of the 211 cases included in our study, only 126 had measures for GVD from the CERAD protocol. It is possible that GVD was not seen on H & E staining and therefore no measure was recorded. Alternatively, historically GVD has not been prioritised as a dementia-related pathology and therefore GVD assessments may have been neglected. We did not use a second marker for GVD; however, we were very careful to count only neurons containing two or more structures with a dense granule surrounded by the halo of a vacuole and it is unlikely that we have overestimated GVD. A marker for GVD has yet to be validated and, given our poor correlations between GVD and NFT as assessed using the CERAD protocol, a consensus regarding the reliability of GVD markers is required.

Tau-IR reliably marks nearly all dense granules associated with GVD and we identified more cases with tau-IR GVD than with the standard assessment protocol using H & E staining. Similarly, a study using antibodies to tubulin found four times more GVD than H & E alone

[38], and the phosphorylated ribosomal protein S6 (pS6) revealed more neurons containing both NFT and GVD than in our study [39], suggesting that GVD can be missed in standard neuropathological protocols using H & E. Thal et al. [15] suggest that tau is not a good marker for GVD owing to its involvement with various pathologies, and another candidate marker for GVD (pS6) revealed more neurons containing both NFT and GVD than in our study [39]; therefore it is possible that GVD-IR is masked by immunoreactivity for NFT and that our measures underestimate GVD when present in NFT.

Our more detailed assessment of tau-IR NFT correlated with that of the CERAD protocol moderately. The CERAD score represents the highest score measured over the entire hippocampal structure and our detailed score is for CA1 only. However, since CA1 is often the most severely affected hippocampal structure [4, 5], we would expect good correlation. If the morphology of tau-IR is not considered, there is potential for occasional neurons severely affected by GVD and neurons with both GVD and NFT to be misclassified as pure NFT, as illustrated in Figs. 1 and 2. This may also contribute to the moderate correlation found.

We found a significant association between both NFT and GVD with dementia. However, when NFT and NP were controlled for, the association between GVD and dementia lost significance. This is in agreement with

Table 7 Ordinal logistic regression models showing the relationships between hippocampal pathologies and severity of clinical dementia

	Model 1			Model 2			Model 3		
	OR	CI	p value	OR	CI	p value	OR	CI	p value
GVD-IR	2.12	(1.23–3.64)	0.007	1.30	(0.69–2.44)	0.422	1.31	(0.68–2.54)	0.417
NFT-IR	2.47	(1.45–4.22)	0.001	1.61	(0.84–3.10)	0.152	3.16	(1.48–6.71)	0.003

Model 1 controlling for age and sex; model 2 additionally controlling for NFT and NP; model 3 additionally controlling for TDP-43 and amyloid deposits

CI confidence interval, GVD granulovacuolar degeneration, IR immunoreactive, NFT neurofibrillary tangles, NP neuritic plaques, OR odds ratio, TDP-43 Tar-DNA binding protein 43

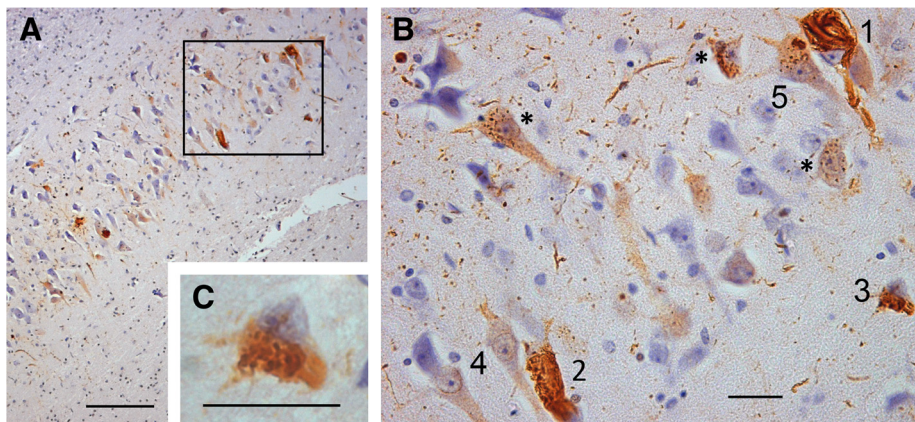

Fig. 1 GVD and NFT at the CA2–CA1 boundary. **a** CA2–CA1 boundary at 159× magnification; scale bar = 100 μm. **b** Marked area in A at 638× magnification; scale bar = 20 μm: 1 NFT bearing neuron, 2, 3 neurons with both GVD granules and fibrils that under low power in A could be mistaken for ‘pure’ NFT, 4 two neurons with diffuse tau staining lacking any clear morphology and showing a clear hard line around the nucleus, 5 a neuron with GVD also containing two larger discrete fibrous bundles, *examples of neurons with GVD. **c** The cell marked 3 at 1600× magnification showing GVD and fibrils; scale bar = 20 μm. CA cornus ammonis, GVD granulovacuolar degeneration, NFT neurofibrillary tangles

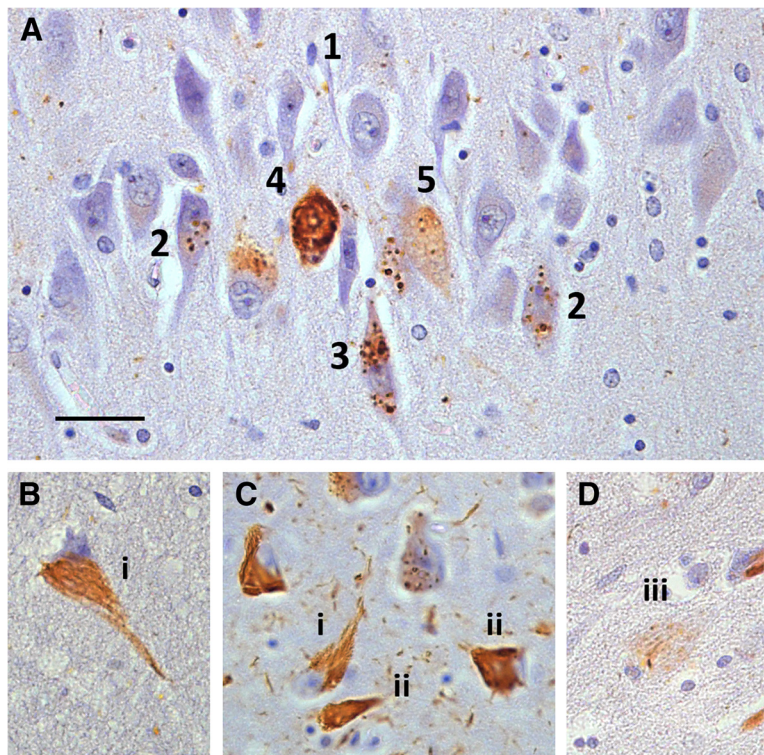

Fig. 2 GVD and NFT progression in the hippocampal CA1 field. **a** Neurons in CA1 at 638× magnification showing various stages of GVD pathology: 1 a few granules in the neuronal cytoplasm staining weakly and one granule not at all for tau, 2, 3 more cytoplasmic granules develop and tau staining increases in intensity, 4 the cell body is completely filled with strongly staining small GVD and could be mistaken for NFT, 5 the neuron appears distended and the cell body is filled with large GVD with distended vacuoles. **b, c, d** CA1 neurons showing NFT progression at 638× magnification: i neurons showing a possible early stage of NFT formation with lightly staining PHF fibres, ii neurons showing robust tau staining of fibrous PHFs, iii ghost tangle. Scale bar = 20 μm. CA cornus ammonis, GVD granulovacuolar degeneration, NFT neurofibrillary tangles, PHF paired helical filament

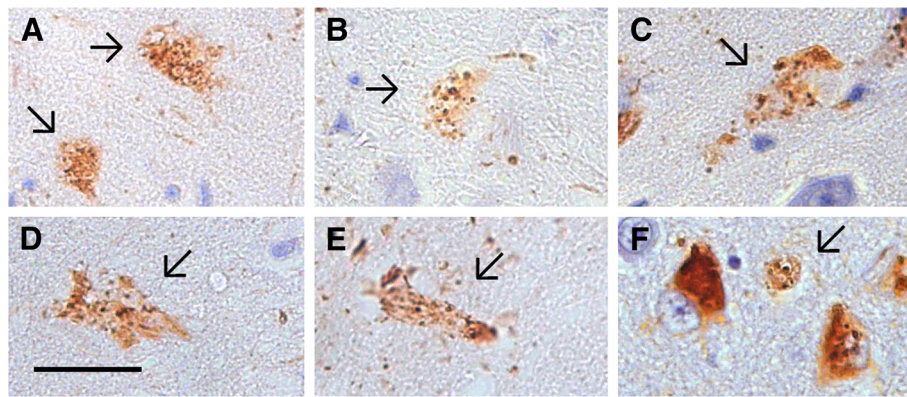

Fig. 3 End stage 'ghost' GVD. **a-f** Examples of possible 'ghost' GVD. All panels at 638x magnification; scale bar = 20 μ m. Arrows, deposits resembling neurons with GVD but with no discernible living cell body or nucleus. GVD granulovacuolar degeneration

results from the study by Keage et al. [28]. In agreement with Ball [40], our results suggest that GVD severity increases as NFT severity increases. A loss of significance can mean that GVD is not an independent contributor to dementia and so is 'unimportant' or that there is some mechanism involving GVD, NFT and plaques that undermines the assumption of independence for this statistical test. With increasing evidence that NFT and GVD share some features, including tau, and not others (e.g., TDP-43 [41]), it is possible that loss of significance reflects some shared process(es) rather than GVD not being an important contributor to dementia. At a mechanistic level, various studies imply that GVD is a pre-tangle and/or contributes to early NFT formation [42, 43]. This conflicts with other studies [12], including ours, which present evidence that GVD can be interpreted as a separate process.

Our estimates of the associations between both severities of GVD and NFT and dementia status may be unreliable because only CA1 scores were included. For a future detailed investigation of the relationships between NFT, GVD and dementia, neocortical and subcortical areas should be included [15].

In agreement with Bondareff et al. [12], in each available case from the CC75C cohort affected by both NFT and GVD we have observed neurons with classic fibrillar NFT only, classic GVD only and, more rarely, neurons with both NFT and GVD (Figs. 1 and 2). While these pathologies can rarely occur together in the same neuron, we do not see neurons in which GVD-like deposits can be interpreted as developing into NFT following the generally accepted progression from pre-tangle to mature NFT to ghost tangle as the CERAD protocol and other studies imply [42, 43]. Rather, NFT and GVD appear to have their own progression in severity (Fig. 2) and their own ghost forms (Figs. 2 and 3). Given the associations between GVD and NFT and dementia presented, our evidence supports previous

suggestions that the formation of NFT and GVD are separate processes that can co-occur in any individual [23].

In comparison, the accepted longitudinal progression for NFT from pre-tangles to mature tangles to extracellular ghosts is also based on similar cross-sectional studies. Our findings suggest that the widely accepted progression of NFT may not be adequate to explain the variations in tau-IR we present. We suggest that the pathways of both granulovacuolar and neurofibrillary tau-IR pathology require careful evaluation to separate and understand the relationships between these two processes and their involvement in dementia. Additional processes may relate to diffuse tau-IR seen in neurons marked in Fig. 2 and these may be associated with AGD [36]. Definitions of what a pre-tangle is need clarification.

Most GVD granules are labelled strongly with tau, suggesting that tau is involved in the development of GVD at an early stage. GVD shows an amorphous structure on electron micrographs [14, 19], shows no fluorescence with thioflavin S [13] and is not marked by mAbs such as 7.51 [12], Alz-50 [25, 44], Tau-1 [17] and PHF-1 [16, 45] recognising epitopes specific to PHFs. The above evidence suggests that PHFs, typical of NFT, are not contained in GVD. Tau aggregation in GVD has been interpreted as representing a second pathway of tau aggregation [12]. Tau as a component of GVD will be missed when using PHF reactive antibodies. Why some neurons develop NFT, GVD or occasionally both is not known but could arise owing to different stress responses in different neuronal subtypes, different neurodegenerative processes or different stress responses within the neurons. Investigations into the initiation and development of GVD may offer alternative therapeutic targets.

Conclusions

Tau in a non-PHF-associated conformation is reliably associated with GVD. Current neuropathological protocols

do not adequately capture the extent of tau-IR pathology and require re-evaluation, in particular, to better assess the contribution of GVD to dementia and differentiate it from pathology of NFT. The relationships between NFT, GVD and pre-tangles are unclear, which has consequences for investigations into tau aggregation, especially at early stages of disease. We recommend that protocols to assess GVD should be developed for routine use.

Additional file

Additional file 1: Table S1. Presenting the severity of hippocampal pathologies with dementia severity. *n* (row%); NFT-IR data from the new protocol; NFT (CERAD) data from the CERAD protocol. (DOC 80 kb)

Abbreviations

Aβ: Amyloid-beta protein; AD: Alzheimer's disease; AGD: Argyrophilic grain disease; CA: Cornu ammonis; CAA: Cerebral amyloid angiopathy; CC75C: Cambridge City over 75s Cohort; CERAD: Consortium to Establish a Registry for Alzheimer's Disease; DSM-IV: *Diagnostic and Statistical Manual of Mental Disorders* 4th edition; GVD: Granulovacuolar degeneration; H & E: Haematoxylin and eosin; IR: Immunoreactive; mAb: Monoclonal antibody; NFT: Neurofibrillary tangles; NP: Neuritic plaques; NT: Neuropil threads; PHF: Paired helical filament; pS6: Phosphorylated ribosomal protein S6; TDP-43: Tar-DNA binding protein 43.

Competing interests

The authors declare that they have no competing interests.

Authors' contributions

SH designed the study, conducted the morphologically based, tau-IR neuropathological surveys and drafted and revised the manuscript. TM designed and conducted all analyses and drafted and revised the manuscript. TP performed the inter-rater survey and drafted and revised the manuscripts. EM-L drafted and revised the manuscript. CB drafted and revised the manuscript. The CC75C collaboration designed the study, generated various clinical and neuropathological (CERAD) data and revised the manuscript. All authors read and approved the final manuscript.

Acknowledgements

The authors thank all of the participants, families and carers in the CC75C study. CC75C is a member study of the Cambridgeshire and Peterborough Collaboration for Leadership in Applied Health Research and Care (CLAHRC). The Cambridge Brain Bank Laboratory (which processed all CC75C cases) is supported by the National Institute for Health Research, Cambridge BioMedical Research Centre. EM-L is supported by the Alzheimer's Society (London, UK).

Author details

¹Department of Public Health and Primary Care, Institute of Public Health, Forvie Site, University of Cambridge School of Clinical Medicine, Box 113 Cambridge Biomedical Campus, Cambridge CB2 0SP, UK. ²Department of Radiology, University of Cambridge School of Clinical Medicine, Box 218, Cambridge Biomedical Campus, Cambridge CB2 0QQ, UK. ³Institute of Neuroscience, Henry Wellcome Building for Neuroecology, Newcastle University, Framlington Place, Newcastle upon Tyne NE2 4HH, UK.

Received: 16 December 2014 Accepted: 11 August 2015

Published online: 28 August 2015

References

- Morris JC, Heyman A, Mohs RC, Hughes JP, van Belle G, Fillenbaum G, et al. The Consortium to Establish a Registry for Alzheimer's Disease (CERAD). Part I. Clinical and neuropsychological assessment of Alzheimer's disease. *Neurology*. 1989;39:1159–65.
- Mirra SS, Heyman A, McKeel D, Sumi SM, Crain BJ, Brownlee LM, et al. The Consortium to Establish a Registry for Alzheimer's Disease (CERAD). Part II. Standardization of the neuropathologic assessment of Alzheimer's disease. *Neurology*. 1991;41:479–86.
- Consortium to Establish a Registry for Alzheimer Disease Neuropathological Assessment. <http://cerad.mc.duke.edu/Neuropathology.htm>. Accessed 24/08/2015.
- Braak H, Braak E. Neuropathological staging of Alzheimer-related changes. *Acta Neuropathol*. 1991;82:239–59.
- Braak H, Alafuzoff I, Arzberger T, Kretschmar H, Del Tredici K. Staging of Alzheimer disease-associated neurofibrillary pathology using paraffin sections and immunocytochemistry. *Acta Neuropathol*. 2006;112:389–404.
- Hyman BT, Phelps CH, Beach TG, Bigio EH, Cairns NJ, Carrillo MC, et al. National Institute on Aging-Alzheimer's Association guidelines for the neuropathologic assessment of Alzheimer's disease. *Alzheimers Dement*. 2012;8:1–13.
- Montine TJ, Phelps CH, Beach TG, Bigio EH, Cairns NJ, Dickson DW, et al. National Institute on Aging-Alzheimer's Association guidelines for the neuropathologic assessment of Alzheimer's disease: a practical approach. *Acta Neuropathol*. 2012;123:1–11.
- Braak H, Braak E. Staging of Alzheimer's disease-related neurofibrillary changes. *Neurobiol Aging*. 1995;16:271–8. discussion 278–84.
- Harrington CR, Mukaetova-Ladinska EB, Hills R, Edwards PC, Montejó De Garcini E, Novak M, et al. Measurement of distinct immunohistochemical presentations of tau protein in Alzheimer disease. *Proc Natl Acad Sci U S A*. 1991;88:5842–6.
- Bondareff W, Wischik CM, Novak M, Amos WB, Klug A, Roth M. Molecular analysis of neurofibrillary degeneration in Alzheimer's disease. An immunohistochemical study. *Am J Pathol*. 1990;137:711–23.
- Braak H, Braak E. Argyrophilic grain disease: frequency of occurrence in different age categories and neuropathological diagnostic criteria. *J Neural Transm*. 1998;105:801–19.
- Bondareff W, Wischik CM, Novak M, Roth M. Sequestration of tau by granulovacuolar degeneration in Alzheimer's disease. *Am J Pathol*. 1991;139:641–7.
- Dickson DW, Ksiazek-Reding H, Davies P, Yen SH. A monoclonal antibody that recognizes a phosphorylated epitope in Alzheimer neurofibrillary tangles, neurofilaments and tau proteins immunostains granulovacuolar degeneration. *Acta Neuropathol*. 1987;73:254–8.
- Ikegami K, Kimura T, Katsuragi S, Ono T, Yamamoto H, Miyamoto E, et al. Immunohistochemical examination of phosphorylated tau in granulovacuolar degeneration granules. *Psychiatry Clin Neurosci*. 1996;50:137–40.
- Thal DR, Del Tredici K, Ludolph AC, Hoozemans JJ, Rozemuller AJ, Braak H, et al. Stages of granulovacuolar degeneration: their relation to Alzheimer's disease and chronic stress response. *Acta Neuropathol*. 2011;122:577–89.
- Holzer M, Gartner U, Stobe A, Hartig W, Gruschka H, Bruckner MK, et al. Inverse association of Pin1 and tau accumulation in Alzheimer's disease hippocampus. *Acta Neuropathol*. 2002;104:471–81.
- Love S, Saitoh T, Quijada S, Cole GM, Terry RD. Alz-50, ubiquitin and tau immunoreactivity of neurofibrillary tangles, Pick bodies and Lewy bodies. *J Neuropathol Exp Neurol*. 1988;47:393–405.
- Simchowicz T. Histologische Studien über die senile Demenz. Histologische und histopathologische Arbeiten über die Grosshirnrinde (Histological studies of senile dementia. Histological and histopathological work over the cerebral cortex). 1911;4:267–444.
- Okamoto K, Hirai S, Iizuka T, Yanagisawa T, Watanabe M. Reexamination of granulovacuolar degeneration. *Acta Neuropathol*. 1991;82:340–5.
- Mena R, Edwards PC, Harrington CR, Mukaetova-Ladinska EB, Wischik CM. Staging the pathological assembly of truncated tau protein into paired helical filaments in Alzheimer's disease. *Acta Neuropathol*. 1996;91:633–41.
- Ball MJ, Lo P. Granulovacuolar degeneration in the ageing brain and in dementia. *J Neuropathol Exp Neurol*. 1977;36:474–87.
- Xu M, Shibayama H, Kobayashi H, Yamada K, Ishihara R, Zhao P, et al. Granulovacuolar degeneration in the hippocampal cortex of aging and demented patients—a quantitative study. *Acta Neuropathol*. 1992;85:1–9.
- Tomlinson BE, Kitchen D. Granulovacuolar degeneration of hippocampal pyramidal cells. *J Pathol*. 1972;106:165–85.
- Yamazaki Y, Matsubara T, Takahashi T, Kurashige T, Dohi E, Hiji M, et al. Granulovacuolar degenerations appear in relation to hippocampal phosphorylated tau accumulation in various neurodegenerative disorders. *PLoS ONE*. 2011;6:e26996.
- Schwab C, DeMaggio AJ, Ghoshal N, Binder LI, Kuret J, McGeer PL. Casein kinase 1 delta is associated with pathological accumulation of tau in several neurodegenerative diseases. *Neurobiol Aging*. 2000;21:503–10.

26. Mann DM. Granulovacuolar degeneration in pyramidal cells of the hippocampus. *Acta Neuropathol.* 1978;42:149–51.
27. Ball MJ. Topographic distribution of neurofibrillary tangles and granulovacuolar degeneration in hippocampal cortex of aging and demented patients. A quantitative study. *Acta Neuropathol.* 1978;42:73–80.
28. Keage HA, Ince PG, Matthews FE, Wharton SB, McKeith IG, Brayne C, et al. Cc75C: Impact of less common and 'disregarded' neurodegenerative pathologies on dementia burden in a population-based cohort. *J Alzheimers Dis.* 2012;28:485–93.
29. Fleming J, Zhao E, O'Connor DW, Pollitt PA, Brayne C. Cohort profile: the Cambridge City over-75s Cohort (CC75C). *Int J Epidemiol.* 2007;36:40–6.
30. APA. Diagnostic and statistical manual of mental disorders. DSM-III-R. Washington: American Psychiatric Association; 1987.
31. Roth M, Tym E, Mountjoy CQ, Huppert FA, Hendrie H, Verma S, et al. CAMDEX. A standardised instrument for the diagnosis of mental disorder in the elderly with special reference to the early detection of dementia. *Br J Psychiatry.* 1986;149:698–709.
32. Neumann M, Sampathu DM, Kwong LK, Truax AC, Micsenyi MC, Chou TT, et al. Ubiquitinated TDP-43 in frontotemporal lobar degeneration and amyotrophic lateral sclerosis. *Science.* 2006;314:130–3.
33. Hodges JR, Davies RR, Xuereb JH, Casey B, Broe M, Bak TH, et al. Clinicopathological correlates in frontotemporal dementia. *Ann Neurol.* 2004;56:399–406.
34. Gwet KL. Computing inter-rater reliability and its variance in the presence of high agreement. *Br J Math Stat Psychol.* 2008;61:29–48.
35. Landis JR, Koch GG. The measurement of observer agreement for categorical data. *Biometrics.* 1977;33:159–74.
36. Kovacs GG, Budka H. Current concepts of neuropathological diagnostics in practice: neurodegenerative diseases. *Clin Neuropathol.* 2010;29:271–88.
37. Bussiere T, Gold G, Kovari E, Giannakopoulos P, Bouras C, Perl DP, et al. Stereologic analysis of neurofibrillary tangle formation in prefrontal cortex area 9 in aging and Alzheimer's disease. *Neuroscience.* 2003;117:577–92.
38. Price DL, Altschuler RJ, Struble RG, Casanova MF, Cork LC, Murphy DB. Sequestration of tubulin in neurons in Alzheimer's disease. *Brain Res.* 1986;385:305–10.
39. Castellani RJ, Gupta Y, Sheng B, Siedlak SL, Harris PL, Collier JM, et al. A novel origin for granulovacuolar degeneration in aging and Alzheimer's disease: parallels to stress granules. *Lab Invest.* 2011;91:1777–86.
40. Ball MJ. Neuronal loss, neurofibrillary tangles and granulovacuolar degeneration in the hippocampus with ageing and dementia. A quantitative study. *Acta Neuropathol.* 1977;37:111–8.
41. Kadokura A, Yamazaki T, Kakuda S, Makioka K, Lemere CA, Fujita Y, et al. Phosphorylation-dependent TDP-43 antibody detects intraneuronal dot-like structures showing morphological characters of granulovacuolar degeneration. *Neurosci Lett.* 2009;463:87–92.
42. Kohler C, Dinekov M, Gotz J. Granulovacuolar degeneration and unfolded protein response in mouse models of tauopathy and Abeta amyloidosis. *Neurobiol Dis.* 2014;71:169–79.
43. Lund H, Gustafsson E, Svensson A, Nilsson M, Berg M, Sunnemark D, et al. MARK4 and MARK3 associate with early tau phosphorylation in Alzheimer's disease granulovacuolar degeneration bodies. *Acta Neuropathol Commun.* 2014;2:22.
44. Carmel G, Mager EM, Binder LI, Kuret J. The structural basis of monoclonal antibody Alz50's selectivity for Alzheimer's disease pathology. *J Biol Chem.* 1996;271:32789–95.
45. Yamaguchi H, Nakazato Y, Kwarabayashi T, Ishiguro K, Ihara Y, Morimatsu M, et al. Extracellular neurofibrillary tangles associated with degenerating neurites and neuropil threads in Alzheimer-type dementia. *Acta Neuropathol.* 1991;81:603–9.

Submit your next manuscript to BioMed Central and take full advantage of:

- Convenient online submission
- Thorough peer review
- No space constraints or color figure charges
- Immediate publication on acceptance
- Inclusion in PubMed, CAS, Scopus and Google Scholar
- Research which is freely available for redistribution

Submit your manuscript at
www.biomedcentral.com/submit

